CLINICAL CASE: SOCKET SHIELD TECHNIQUE



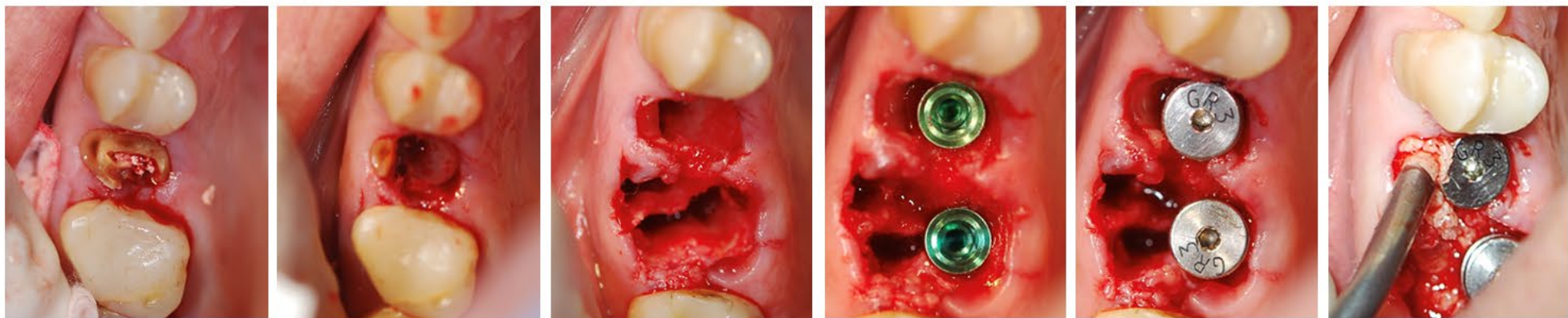

Initial situation

Socket Shield Technique

Implant placement

Novabone Putty



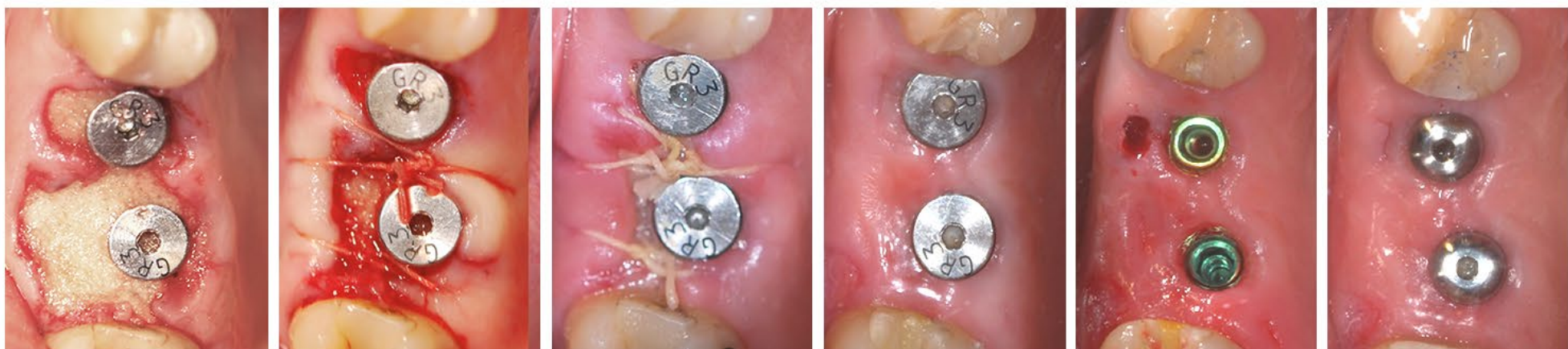

Suture

One week control

Two weeks control

Healing abutments



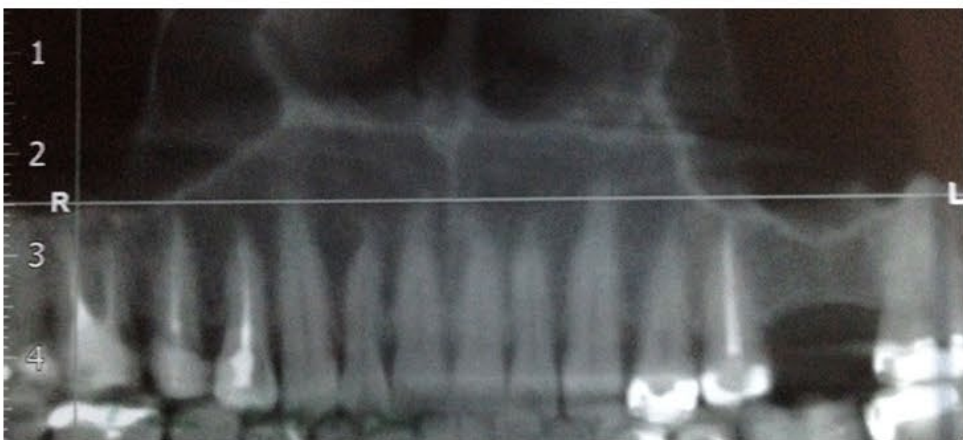

Initial situation



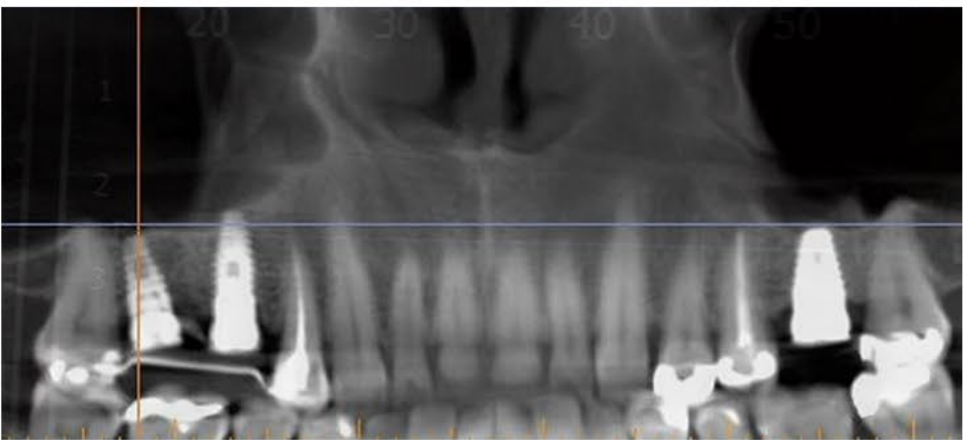

Final situation



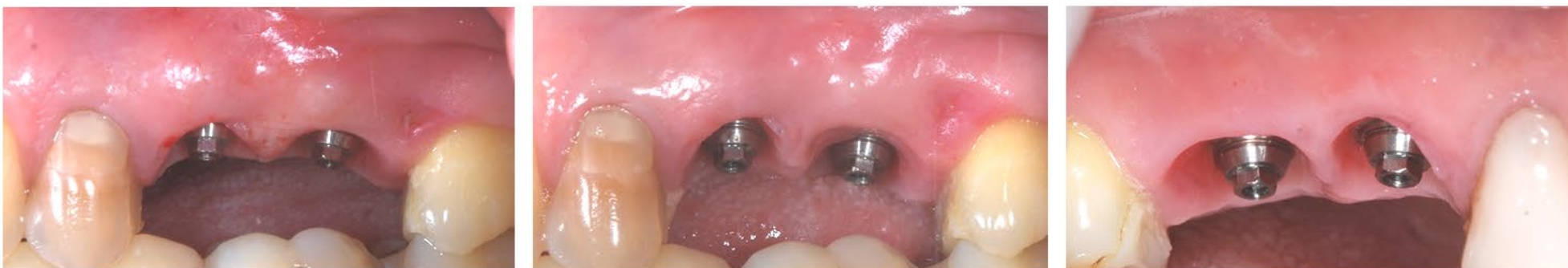

12 month control

24 month control

36 month control



Dr. Marcelo Ferrer, DDS
Periodontist and Implantology Specialist
Postgraduated Program Director
San Sebastian University

