CLINICAL CASE: FOLLOW UP 6 YEARS WITH NOVABONE



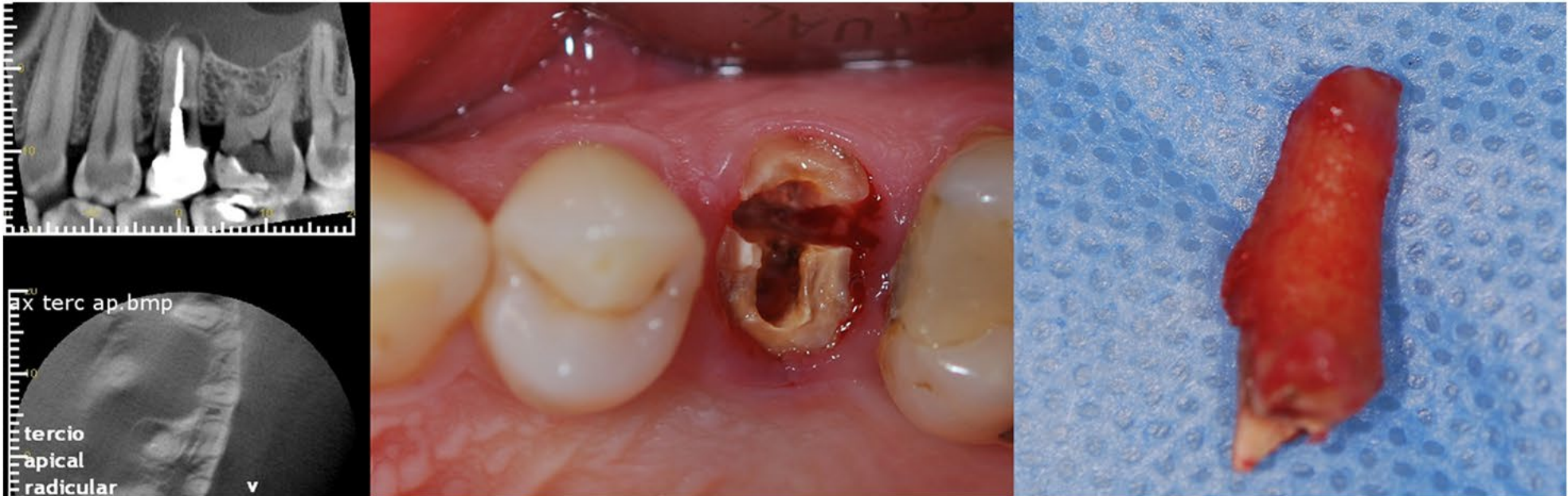

Initial Situation



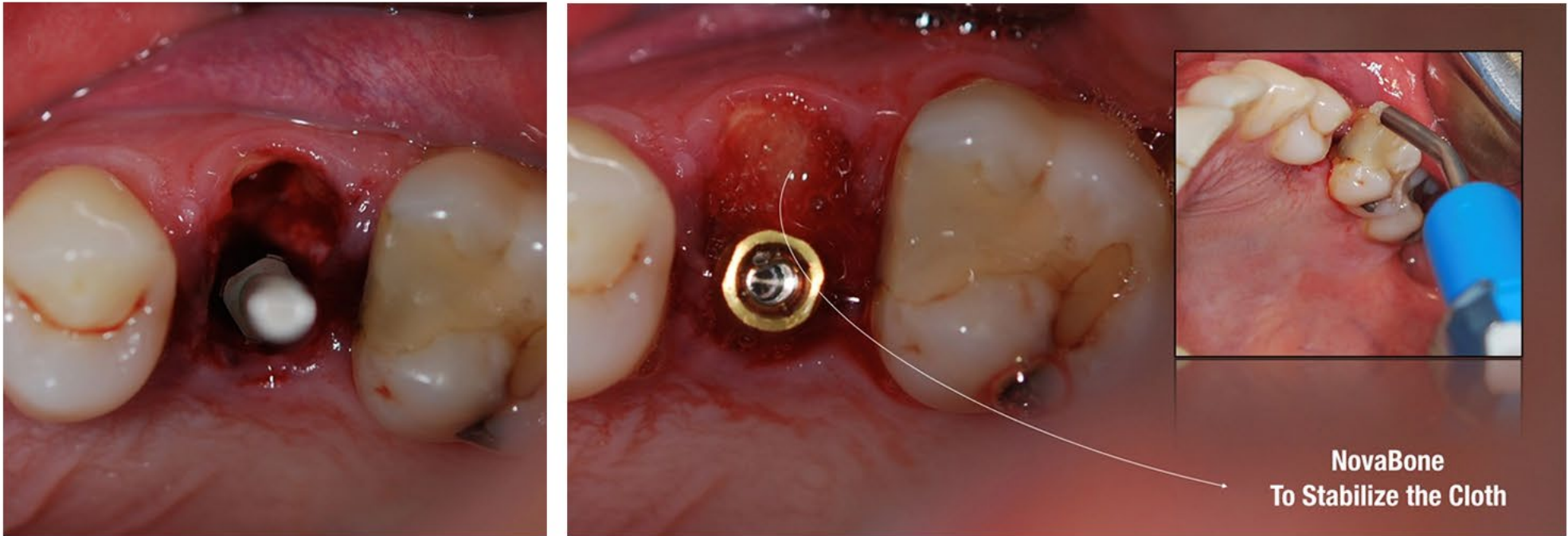

NovaBone
To Stabilize the Cloth



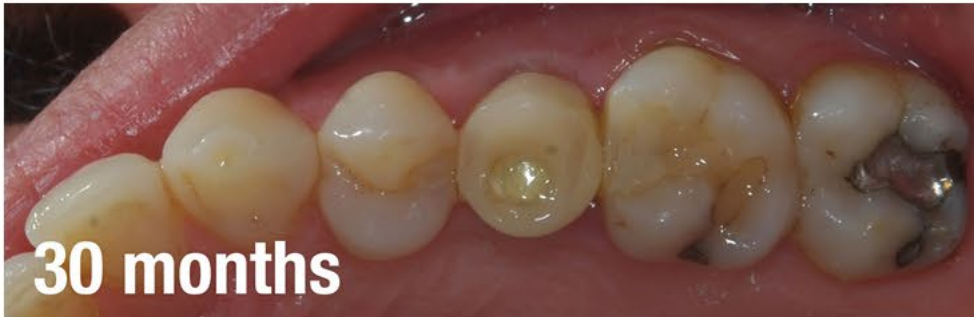

30 months



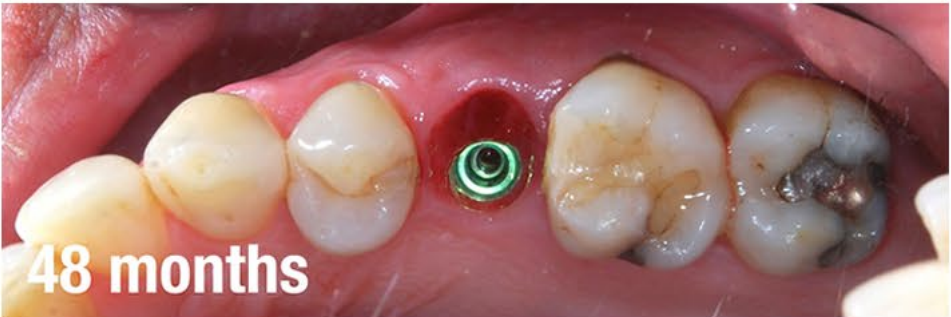

48 months



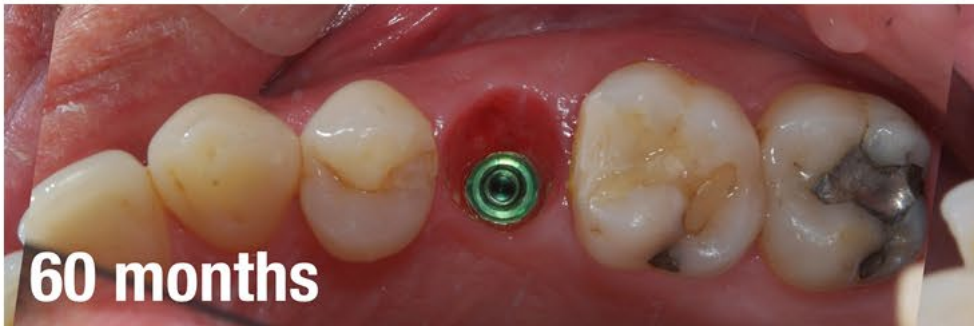

60 months



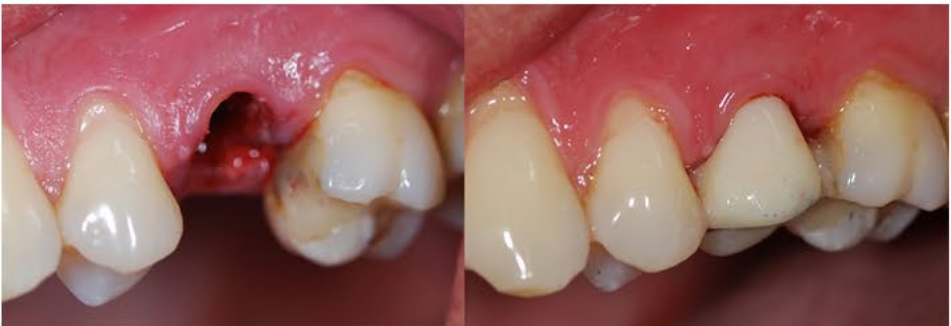

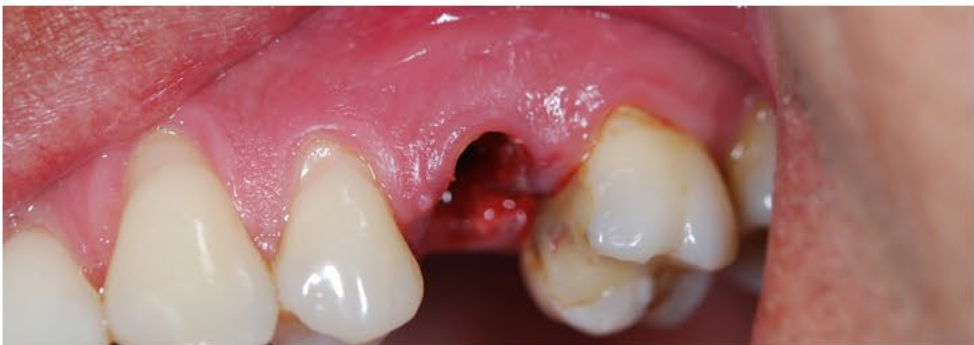

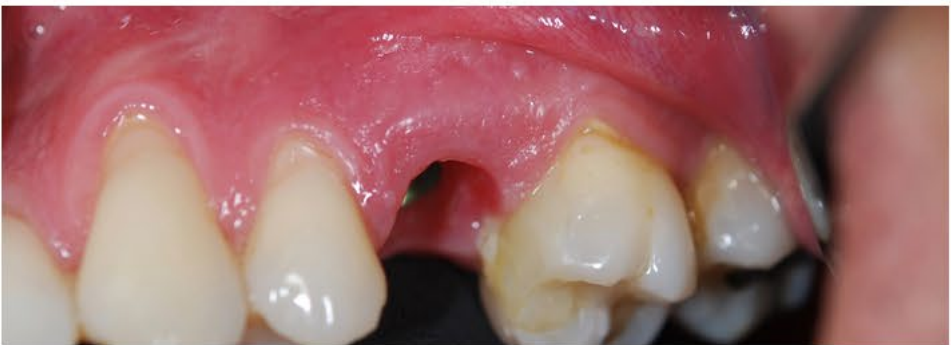

CLINICAL CASE: FOLLOW UP 6 YEARS WITH NOVABONE



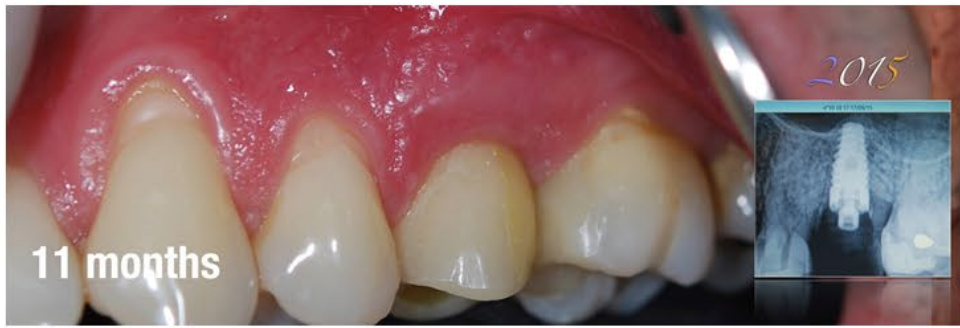

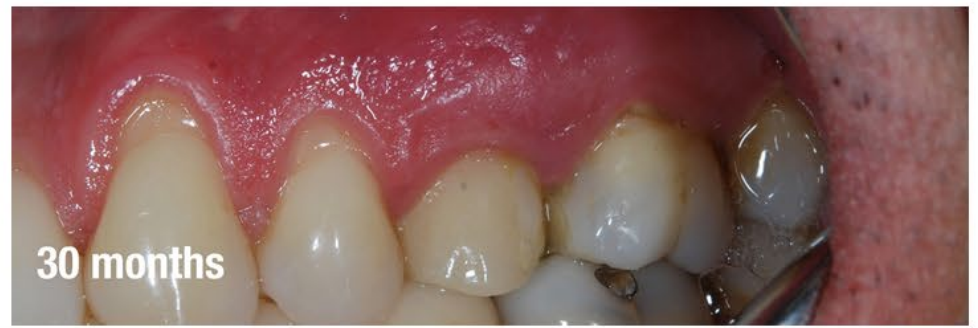

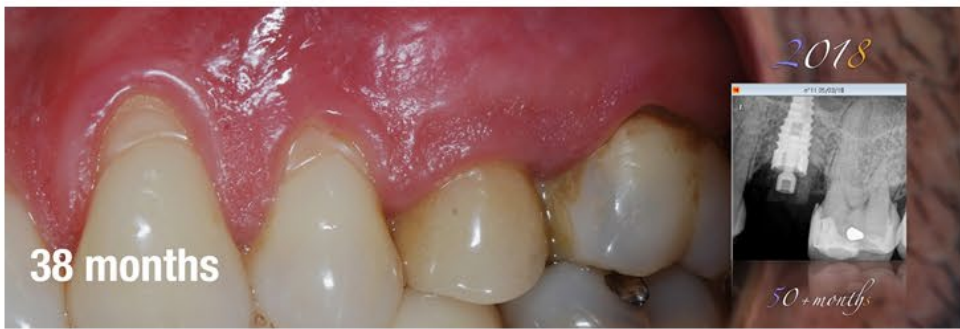

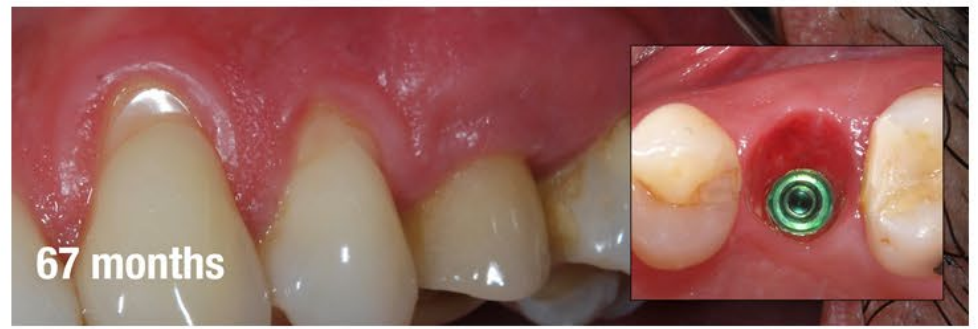

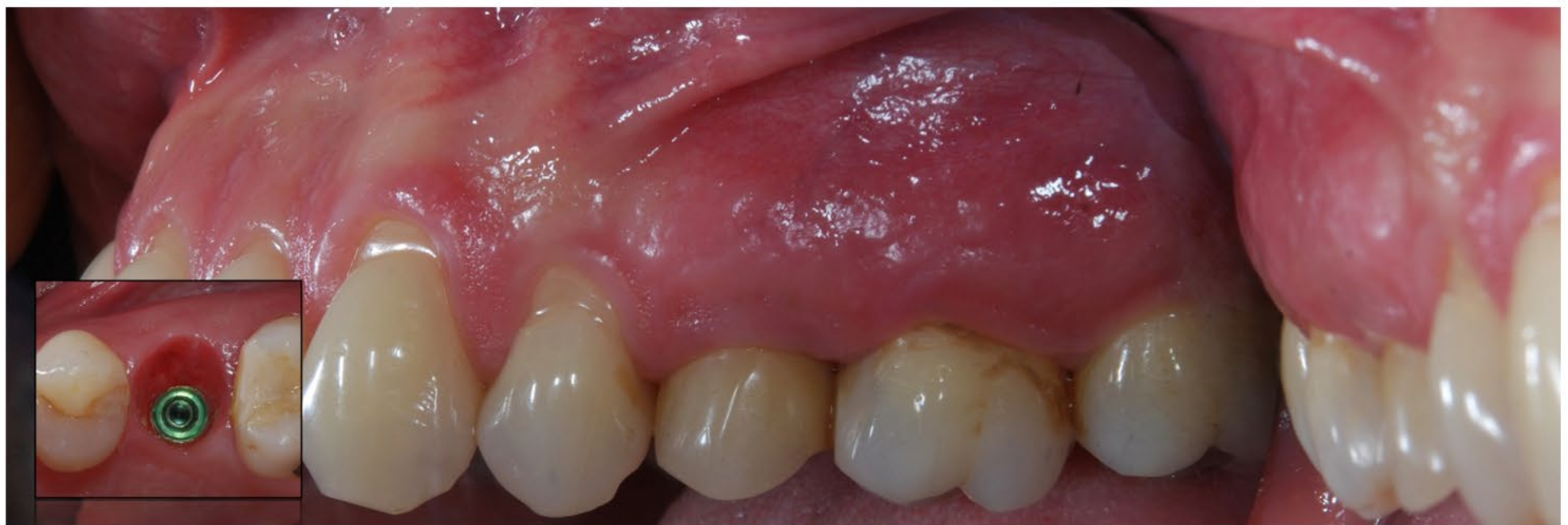

2014

2014

2015

2018

2019



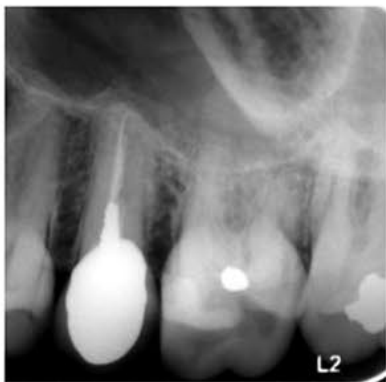

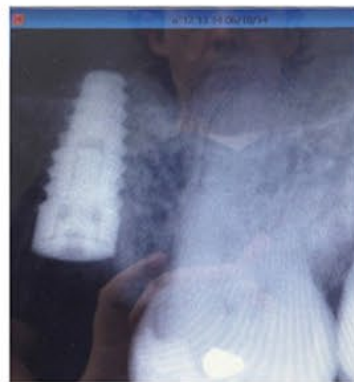

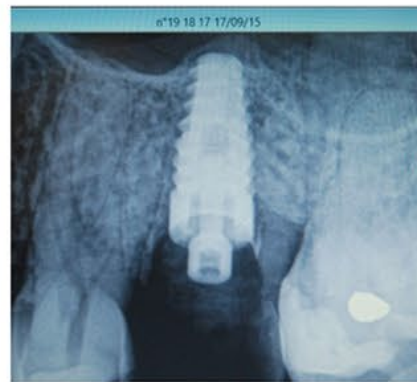

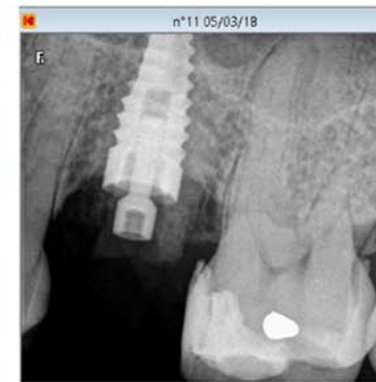

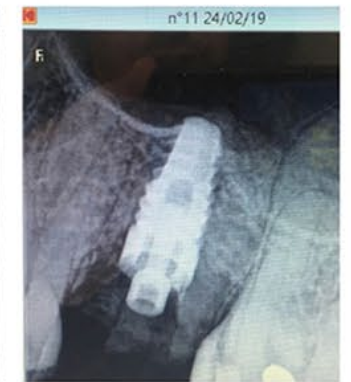

Day 0

12 months

40+ months

53+ months



Dr. Marcelo Ferrer, DDS
Periodontist and Implantology Specialist
Postgraduated Program Director
San Sebastian University

