

HISTOMORPHOMETRY RESULTS USING NOVABONE AS BONEGRAFT AFTER 6 MONTHS



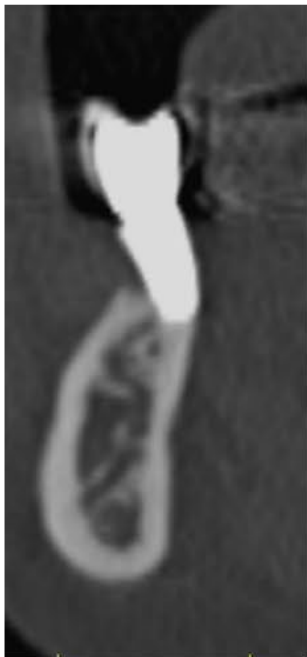

CBCT Initial situation



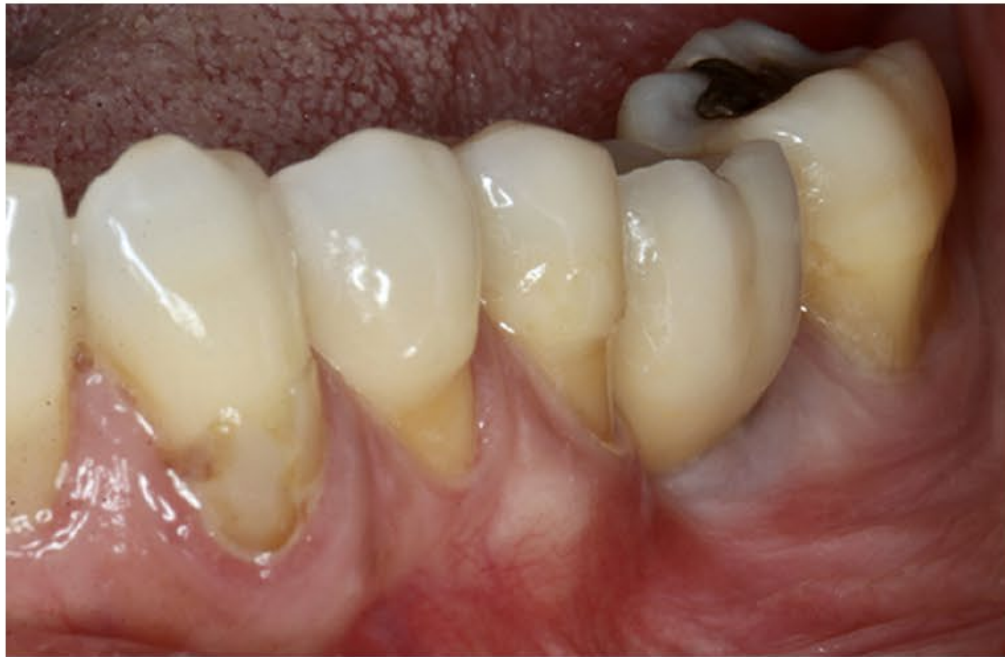

Initial clinical situation



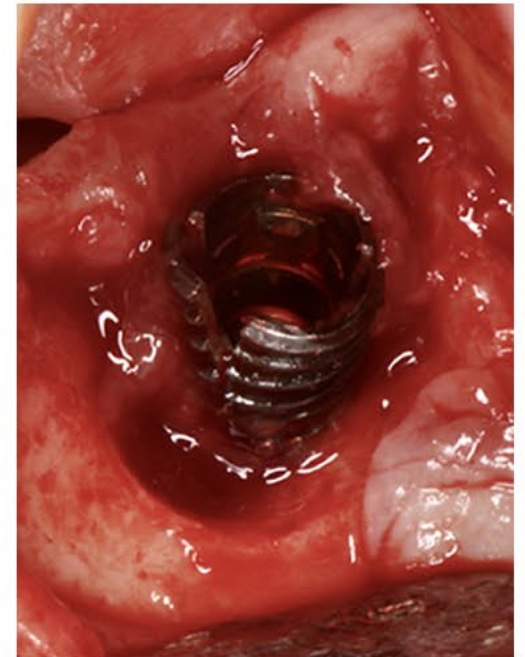

Fractured implant



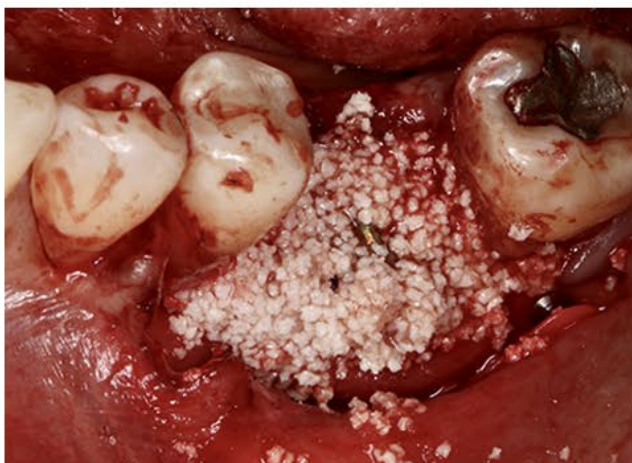

Use of Novabone as bone graft



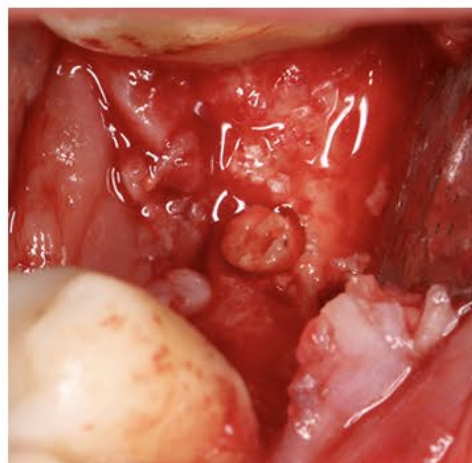

Biopsy of the bone sector



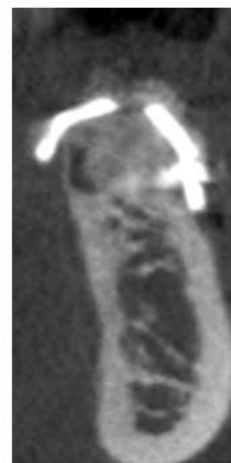

Histomorphometry of the biopsies collected after 6 months show an enormous quantity of native bone



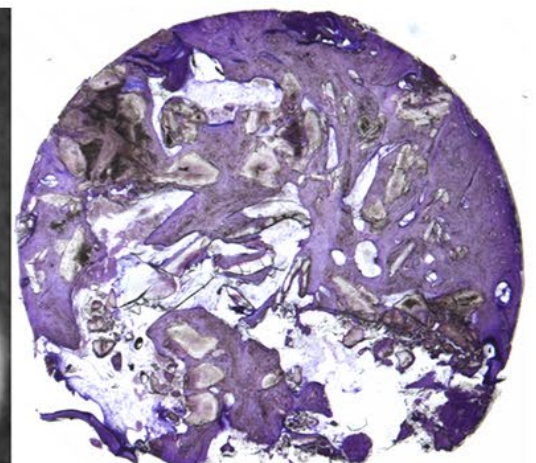

Final clinical situation



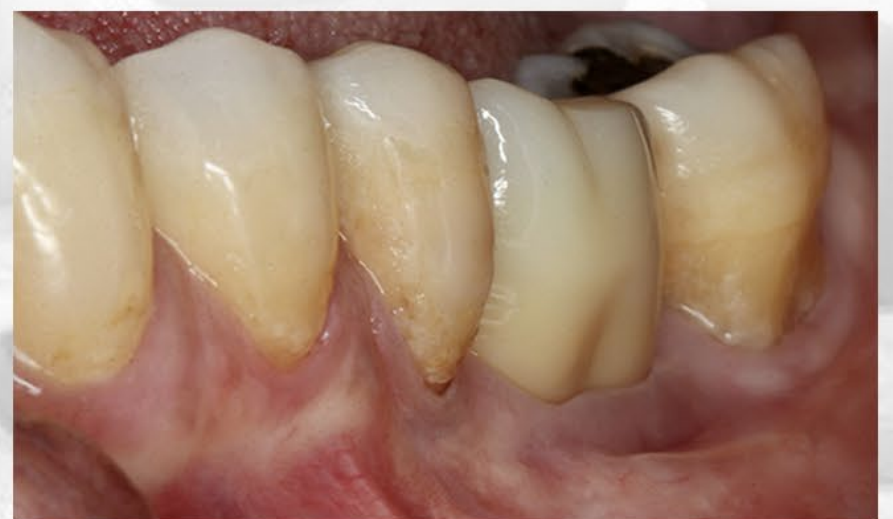

Dr. Filipe Lopes. DDS, DMD

DDS and DMD University of Porto in Portugal.
Clinical lecturer Postgraduate programme in oral rehabilitation
at the Faculty of Dental Medicine of the University of Porto.
CEO of the Centro Português de Medicina Dentária—Portugal
Implant Dental Center, the Centro de Ortodontia Damon
Portugal and the Centro de Medicina Dentária de Braga.